



कलावती सरन बाल चिकित्सालय  
 KALANATI SARAN CHILDREN'S HOSPITAL  
 बंगला साहिब मार्ग, नई दिल्ली-110004, Bangla Sahib Marg, New Delhi-110004

क्लीनिकल हिमेटोलॉजी लैब  
 CLINICAL HAEMATOLOGY LAB

नाम Name	Kanika	आयु / Age	बोध / Sex
C.R. No.	14515	Consultant	R. Singh
Ward/OPD	0215	Unit/Bed No.	
Date/Time	9/6/24	EDTA/Citrate/Heparin/NI	
Nature of Anticoagulant			
Diagnosis/History	CRF	Signature of the Doctor	
Today's Lab Ref. No.		Time of Receipt	

INCOMPLETE FORM IS NOT ACCEPTABLE



WBC IP Message  
 Lymphocytosis  
 Blasts/Abn Lympho?

RBC IP Message  
 Anisocytosis  
 Macrocytosis  
 Anemia

PLT IP Message  
 PLT Abn Distribution  
 Thrombocytopenia

1110 - 20230107646

Lab 15  
207

कलावती सरान बाल बिरिकिस्पताल  
KALAWATI SARAN CHILDREN HOSPITAL  
बंगला साहिब मार्ग नई दिल्ली, BANGLA SAHIB MARG NEW DELHI-110001

MICROBIOLOGY LABORATORY  
(Room No. 232, 2<sup>nd</sup> Floor, JCA Building)

13

Name of Patient: Karthik Age 1 1/2 (yrs) / 0 (mths) Sex: M/F/Not known

Sample Date: 16/09/2015 CL No. 26740 Ward/OPD Unit: W2C4

Clinical Details: ? Provisional Diagnosis: Aplastic Anaemia Fever (Yes/No)          Duration          da

Investigation Required: Hep B Profile (BY ELISA),

Hemoglobin	g/dl	HBsAg	Nonreactive
TLC		Anti HCV	Nonreactive
DLC		IgM HEV	
Platelet Count	/mm <sup>3</sup>	IgM HAV	
Shock	Yes/No		

Patient Address & Phone No.  
Jilla Jihar Haryana

Note: At least 1-2 ml blood sample required for Procalcitonin, complement, immunoglobulin levels, TTG and TORCH profile. Use SPECIAL INVESTIGATION FORM (GREEN)

Hep B, Hep C

Signature: [Signature]

LABORATORY REPORT :

Serology Tests			ELISA Tests	
TEST	RESULT	Value / Titre	TEST	RE
reactive Protein'	Negative / Positive		Dengue IgM	Negative /
actor'	Negative / Positive		Dengue NS1 antigen	Negative /
	Negative / Positive		Chikungunya IgM	Negative /
(RPR Test)	Negative / Positive		Scrub typhus IgM	Negative /
Pv/Pm/Po	Negative / Positive		Leptospira IgM	Negative /
R.Fal	Negative / Positive		Hepatitis B (HBsAg)	Negative / P
Tidal test	TO		Anti-HCV	Negative / P
	TH		Hepatitis A IgM	Negative / P
	TAH		Hepatitis E IgM	Negative / P

Interpretation: \*Turbidimetry IQ: Equivocal  
Kindly correlate laboratory results with the patient's history and clinical findings  
For equivocal (IQ) results, follow up testing is recommended after 1-5 days

Sample No.: 12311 KARTHIK U2C5      Rack:  
 Patient ID:      Ward:  
 Name:      Birth:  
 Sample Comment:

**Positive Count**

WBC	6.44	[10 <sup>3</sup> /uL]		
RBC	2.26	- [10 <sup>6</sup> /uL]		
HGB	7.0	- [g/dL]		
HCT	22.6	- [%]		
MCV	100.0	[fL]		
MCH	31.0	[pg]		
MCHC	31.0	[g/dL]		
PLT	34	- [10 <sup>3</sup> /uL]		
RDW-SD	63.2	+ [fL]		
RDW-CV	18.1	+ [%]		
PDW	10.3	[fL]		
MPV	9.5	[fL]		
P-LCR	20.8	[%]		
PCT	0.03	- [%]		
NRBC	0.01	[10 <sup>3</sup> /uL]	0.2	[%]
NEUT	2.67	[10 <sup>3</sup> /uL]	41.4	[%]
LYMPH	3.22	[10 <sup>3</sup> /uL]	50.0	[%]
MONO	0.35	[10 <sup>3</sup> /uL]	5.4	[%]
EO	0.19	[10 <sup>3</sup> /uL]	3.0	[%]
BASO	0.01	[10 <sup>3</sup> /uL]	0.2	[%]
IG	0.03	[10 <sup>3</sup> /uL]	0.5	[%]
RET		[%]		[10 <sup>6</sup> /uL]
IRF		[%]		
LFR		[%]		
MFR		[%]		
HFR		[%]		
RET-He		[pg]		
IPF		[%]		
WBC-BF		[10 <sup>3</sup> /uL]		
RBC-BF		[10 <sup>6</sup> /uL]		
MN		[10 <sup>3</sup> /uL]		[%]
PMN		[10 <sup>3</sup> /uL]		[%]
TC-BF#		[10 <sup>3</sup> /uL]		

WBC IP Message

RBC IP Message  
Anemia

PLT IP Message  
Thrombocytopenia

WDF



RET



PLT-F



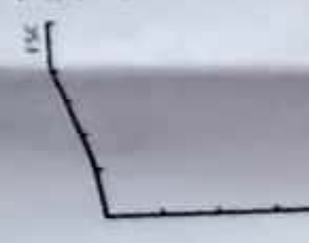

RBC



PLT



Sample No.: 12311 KARTHIK  
Patient ID:  
Name:

कलावती सरन बाल चिकित्सालय  
KALAWATI SARAN CHILDREN'S HOSPITAL  
बंगला साहिब मार्ग, नई दिल्ली-110001, Bangla Sahib Marg, New Delhi-110001

क्लिनिकल हिमेटोलॉजी लैब  
CLINICAL HAEMATOLOGY LAB

नाम /Name Karthik लिंग /Sex \_\_\_\_\_  
C.R. No. 12311  
Ward/OPD U2C5  
Date/Time 14/05/24  
Nature of Anticoagulant EDTA/Citrate/Heparin/Nil  
Diagnosis/History CBC Post BT  
Today's Lab. Ref. No. \_\_\_\_\_

आयु /Age \_\_\_\_\_

Consultant Dr. V. Singh

Unit/Bed No. \_\_\_\_\_

Signature of the Doctor [Signature]

Time of Receipt \_\_\_\_\_

INCOMPLETE FORM IS NOT ACCEPTABLE

HFR  
RET-He  
IPF

[%]  
[%]  
[pg]  
[%]

WBC-BF  
RBC-BF  
MN  
PMN  
TC-BF#

[ $10^3/uL$ ]  
[ $10^6/uL$ ]  
[ $10^3/uL$ ]  
[ $10^3/uL$ ]  
[ $10^3/uL$ ]

WBC IP Message

RBC IP Message  
Anemia

[ $10^6/uL$ ]



RBC

PLT-F



PLT

PLT IP Message  
Thrombocytopenia

DR. P. S. HARDINGE MEDICAL COLLEGE & SMT. SUCHETA KRIPLANI HOSPITAL  
NEW DELHI  
DEPARTMENT OF RADIO DIAGNOSIS

NAME: KARTIK	AGE/SEX: 17Y/M	REGISTRATION NO:
REFERRED BY: PEDIATRIC UNIT 2	CT NO: 6773/23	DATE: 11/11/23
CLINICAL DIAGNOSIS: K/C/O APLASTIC ANEMIA, FEBRILE ILLNESS		

NCCT PNS, CECT NECK AND CHEST

CT SCANNING OF THE NECK, CHEST AND ABDOMEN WAS OBTAINED AFTER INTRAVENOUS IODINATED CONTRAST. NO ADVERSE REACTIONS SEEN. STUDY:

- There is *e/o* polypoidal thickening seen in bilateral maxillary sinuses. Thickening seen in bilateral posterior ethmoidal and sphenoid sinuses. Thickening seen in bilateral nasal cavity.
- The study shows normal aeration in bilateral anterior ethmoidal air cells. Frontal sinuses are not pneumatized.
- Left ostio-meatal complex is blocked. Right ostio-meatal complex is patent.
- B/L fronto-ethmoidal recesses are patent.
- B/L Spheno-ethmoidal recesses are patent.
- No significant deviation of nasal septum is seen.
- No *e/o* any bony destruction is seen.
- The orbits are normal.
- Oropharynx and Nasopharynx appears normal.

FINDINGS IN NECK:

- Fossa of Rosenmüller on both sides appears normal.
- Tongue musculature appears normal.
- Retromolar region appears normal.
- Bilateral Valleculae and pyriform sinuses appear normal.
- Thyroid gland appears normal in size, shape and attenuation.

Sample No.: KARTIK 11131 U2C5 Rack:   
 Patient ID: Ward:   
 Name:   
 Sample Comment:

Position: 07/05/2024 Doctor:   
 Birth: Nickname: XN

*Handwritten notes:*  
 20/24  
 Anemia  
 [Signature]

**Positive Morph. Count**

WBC	8.54	[10 <sup>3</sup> /uL]	
RBC	2.65	[10 <sup>6</sup> /uL]	
HGB	8.3	[g/dL]	
HCT	25.1	[%]	
MCV	94.7	[fL]	
MCH	31.3	[pg]	
MCHC	33.1	[g/dL]	
PLT	4 *	[10 <sup>3</sup> /uL]	
RDW-SD	60.5 +	[fL]	
RDW-CV	18.3 +	[%]	
PDW	----	[fL]	
MPV	----	[fL]	
P-LCR	----	[%]	
PCT	----	[%]	
NRBC	0.00	[10 <sup>3</sup> /uL]	0.0 [%]
NEUT	4.56 *	[10 <sup>3</sup> /uL]	53.4 * [%]
LYMPH	3.15 *	[10 <sup>3</sup> /uL]	36.9 * [%]
MONO	0.57 *	[10 <sup>3</sup> /uL]	6.7 * [%]
EO	0.24	[10 <sup>3</sup> /uL]	2.8 [%]
BASO	0.02	[10 <sup>3</sup> /uL]	0.2 [%]
IG	0.06 *	[10 <sup>3</sup> /uL]	0.7 * [%]
RET		[%]	
IRF		[%]	
LFR		[%]	
MFR		[%]	
HFR		[%]	
RET-He		[pg]	
IPF		[%]	
WBC-BF		[10 <sup>3</sup> /uL]	
RBC-BF		[10 <sup>6</sup> /uL]	
MN		[10 <sup>3</sup> /uL]	[%]
PMN		[10 <sup>3</sup> /uL]	[%]
TC-BF#		[10 <sup>3</sup> /uL]	



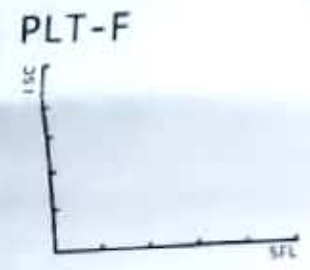

WBC IP Message  
Atypical Lympho?

RBC IP Message  
Anemia

PLT IP Message  
PLT Abn Distribution  
Thrombocytopenia

Sample No. KARTIK 11131 UZCS  
 Patient ID:  
 Name:  
 Sample Comment:

Ward: Rack:

*Handwritten notes:*  
 27/12/20  
 Anemia  
 [Signature]

WDF

Positive Morph. Count

WBC	8.54	[10 <sup>3</sup> /uL]		
RBC	2.65	[10 <sup>6</sup> /uL]		
HGB	8.3	[g/dL]		
HCT	25.1	[%]		
MCV	94.7	[fL]		
MCH	31.3	[pg]		
MCHC	33.1	[g/dL]		
PLT	4 *	[10 <sup>3</sup> /uL]		
RDW-SD	60.5 +	[fL]		
RDW-CV	18.3 *	[%]		
PDW	----	[fL]		
MPV	----	[fL]		
P-LCR	----	[%]		
PCT	----	[%]		
NRBC	0.00	[10 <sup>3</sup> /uL]	0.0	[%]
NEUT	4.56 *	[10 <sup>3</sup> /uL]	53.4 *	[%]
LYMPH	3.15 *	[10 <sup>3</sup> /uL]	36.9 *	[%]
MONO	0.57 *	[10 <sup>3</sup> /uL]	6.7 *	[%]
EO	0.24	[10 <sup>3</sup> /uL]	2.8	[%]
BASO	0.02	[10 <sup>3</sup> /uL]	0.2	[%]
IG	0.06 *	[10 <sup>3</sup> /uL]	0.7 *	[%]
RET		[%]		[10 <sup>6</sup> /uL]
IRF		[%]		
LFR		[%]		
MFR		[%]		
HFR		[%]		
RET-He		[pg]		
IPF		[%]		
WBC-BF		[10 <sup>3</sup> /uL]		
RBC-BF		[10 <sup>6</sup> /uL]		
MN		[10 <sup>3</sup> /uL]		[%]
PMN		[10 <sup>3</sup> /uL]		[%]
TC-BF#		[10 <sup>3</sup> /uL]		

WBC IP Message  
 Atypical Lympho?

RBC IP Message  
 Anemia



Department of Pediatric Cardiac Science  
Sir Ganga Ram Hospital

NEERAJ AGGARWAL

MD, DM, FRCR, FRCR (Pediatric Cardiology)  
Senior Lecturer, Cardiology  
Sir Ganga Ram Hospital  
New Delhi, India  
Phone No. 23234

Dr. MRIDUL AGGARWAL

MD, DM, FRCR, FRCR (Pediatric Cardiology)  
Senior Lecturer, Cardiology  
Sir Ganga Ram Hospital  
New Delhi, India  
Phone No. 23234

28/12/23  
Kardiolog

Kardiolog

28/12/23

ECHO

- Normal Echo study
- No vegetations seen on
- No MR / AR



KILKARI TRUST

Regd. No.464

# KILKARI TRUST

Mob.: 8588981217

You Think, You Care, You give.

Ref. No.: .....

Date : .....

27/06/2024

श्रीवा मै,  
संस्थापक सहायिका  
किल्कारी वरुड  
नई दिल्ली,  
सहायिका,  
मै, कुलबीर कार्तिक का पिता आपसे आवेदन करता हूँ  
कि मेरे बच्चे के इलाज में सहायता करें। मेरे  
बच्चे को ब्लड कैंसर हो रहा है। दिन पे  
दिन इसकी परेशानी बढ़ती जा रही है। कैंसर  
बहुत जानलेवा बीमारी है। इसका इलाज कलावती  
होस्पिटल से हो रहा है। मै बहुत दूर से आता  
हूँ बच्चे के इलाज के लिए। मेरा परिवार जिन  
भर आपका आभारी रहेगा। कृपया करके मेरे बच्चे  
पर अपना आशीर्वाद बनाए।

प्राची  
कुलबीर

